

# Journal of the Medical Sciences (Berkala Ilmu Kedokteran)

Volume 53, Number 1, 2021; 103-109 http://dx.doi.org/1019106/JMedSci005201202110

## Excellent response of rituximab and bendamustine in elderly patient with relapsed diffuse large B-cell lymphoma: a case report

#### Wiwiek Probowati<sup>1</sup>, Merari Panti Astuti<sup>2</sup>, Bambang Purwanto Utomo<sup>3</sup>, Mardiah Suci Hardianti<sup>4</sup>, Ibnu Purwanto<sup>4\*</sup>

<sup>1</sup>Department of Internal Medicine, <sup>2</sup>Department of Radiology, Faculty of Medicine, Universitas Kristen Duta Wacana/Bethesda Hospital, Yogyakarta, 3Radiology Department, Faculty of Medicine, Public Health and Nursing, Universitas Gadjah Mada/Dr.Sardjito General Hospital, Yogyakarta, <sup>4</sup>Division of Hematology and Medical Oncology, Department of Internal Medicine, Faculty of Medicine, Public Health and Nursing, Universitas Gadjah Mada/Dr.Sardjito General Hospital, Yogyakarta, Indonesia

#### **ABSTRACT**

Submited: 2020-10-17 Rituximab in combination with cyclophosphamide, doxorubicin, vincristine, Accepted : 2020-12-09 and prednisone (R-CHOP) is currently the most widely used first-line therapy for aggressive B-cell lymphomas. However, many patients, including those with organ dysfunction, may not tolerate the toxicities associated with this regimen. Recent data from the phase III study group indolent lymphomas (StiL) non-Hodgkin lymphoma (NHL)-1 trial suggested that bendamustine plus rituximab were superior in effectiveness and tolerability compared to R-CHOP in the treatment of indolent and mantle cell lymphomas. Preliminary study has indicated the effective use of bendamustine alone or in combination in the treatment of aggressive B-cell lymphomas as well. A 70-year-old male with heavily treated relapsed diffuse large B-cell lymphoma (DLBCL) showed complete remission (CR) after receiving 8 cycles of rituximab in combination with bendamustine as 3rd line treatment. Bendamustine has demonstrated considerable efficacy and well-tolerated therapy in relapsed DLBCL patients. Our case report demonstrated that treating patients with bendamustinebased regimen, even in the setting of organ impairment and elderly is safe and effective. Given the increasing evidence of its effectiveness, further investigation of bendamustine's safety and tolerability aspects in special groups is recommended such as those with renal impairment.

#### ABSTRAK

Rituximab yang dikombinasikan dengan siklofosfamid, doksorubisin, vinkristin, dan prednison (R-CHOP) merupakan terapi lini pertama yang paling banyak digunakan untuk limfoma sel-B agresif. Namun, banyak pasien, termasuk mereka yang mengalami disfungsi organ, tidak mentolerir efek toksik terkait dengan rejimen ini. Data terbaru dari kelompok studi fase III limfoma yang berkembang lambat (StiL) non-Hodgkinlymphoma (NHL)-1 menunjukkan bahwa bendamustine plus rituximab lebih efektif dan ditolerir dibandingkan R-CHOP dalam pengobatan sel limfoma yang berkembang lambat dan mantel sel limfoma. Penelitian pendahuluan menunjukkan efektivitas penggunaan bendamustine secara tunggal atau kombinasi dalam pengobatan limfoma sel B yang agresif. Seorang laki-laki berusia 70 tahun dengan limfoma sel B besar (DLBCL) menunjukkan remisi lengkap (CR) setelah menerima 8 siklus rituximab dalam kombinasi dengan bendamustine sebagai pengobatan lini ke-3. Bendamustine menunjukkan efektivitas yang cukup besar dan ditoleransi dengan baik pada pasien DLBCL yang kambuh. Laporan kasus kami menunjukkan bahwa terapi pasien DLBCL dengan rejimen berbasis first line therapy; relapsed; bendamustine efektif dan aman, bahkan pada pasien usia lanjut dengan rituximab and gangguan fungsi organ. Mengingat semakin banyak bukti efektivitasnya, penelitian lebih lanjut tentang keamanan dan tolerabilitas bendamustine pada kelompok khusus direkomendasikan, seperti pasien dengan gangguan ginjal.

Keywords:

diffuse large B-cell lymphoma; bendamustine; complete remission;

### **INTRODUCTION**

Diffuse large B-cell lymphoma (DLBCL) is an aggressive subtype of non-Hodgkin lymphoma (NHL) which commonly occurs in older patients, with median age of 70 years at diagnosis.<sup>1,2</sup> The combination of rituximab with cyclophosphamide, doxorubicin, vincristine and prednisone (R-CHOP) is the standard first line treatment regimen in patients with CD20+ DLBCL. However, most of the evidence supporting the use of R-CHOP apply to patients younger than 80 years with limited comorbidities, thus many of the elderly and frail patients might be classified as unsuitable for this regimen.<sup>3-5</sup> Furthermore, many of the reduced-dose variant of this regimen still associated with intolerable toxicities for elderly.<sup>4,6,7</sup>

worldwide Bendamustine is а cvtotoxic alkylating agent approved and used for treating a number of malignancies lymphoid (chronic lymphocytic leukemia and other indolent NHL) in Europe and the US.<sup>8</sup> The drug consists of an alkylating nitrogen mustard groupbound to a purine-like benzimidazole ring.9-11 Preclinical studies and clinical observations suggested that bendamustine has limited cross-resistance with other alkylating agents. In addition, it demonstrates significant synergism with anti-CD20 monoclonal antibody rituximab andpurine analogues.<sup>12,13</sup> Based on two multicenter randomized studies. bendamustine has received approval for second-line therapy in relapsed/refractory indolent NHL.<sup>11,14</sup>

A growing body of evidence suggested good efficacy and acceptable tolerability of bendamustine as the first-line option for indolentlymphoma, mantle celllymphoma (MCL), and selected patients with aggressive lymphoma.<sup>15,16</sup> Consequently, bendamustine-rituximab (BR) was tested in DLBCL patients, initially in relapse/ refractory settings and then also as firstline treatment.<sup>17-19</sup> Here we reported the safe and effective use of bendamustine in combination with rituximab for second relapse DLBCL case in a frail elderly with several comorbidities who received prior R-CHOP treatment.

#### CASE REPORT

In January 2011, a 72-years-old male presented with enlarged cervical mass with B symptoms for 2 months (FIGURE 1). Biopsy of the mass was performed and he was diagnosed with Ann Arbor stage 3, CD20 (+), high grade DLBCL. His baseline LDH was 675 with performance status of class 1 eastern cooperative oncology group (ECOG). During March until September 2011, he was treated with 8 cycles of R-CHOP chemotherapy every 3 weeks, which comprised of rituximab 375 mg/m<sup>2</sup>, cyclophosphamide 750 mg/m<sup>2</sup>, doxorubicin 50 mg/m<sup>2</sup>, vincristine 1.4 mg/m<sup>2</sup>, and prednisone 80 mg/m<sup>2</sup>. He achieved complete response upon completion of chemotherapy. Six years later he experienced locoregional recurrence and was treated with 3 cycles R-CHOP chemotherapy. He did not receive full regimen of 6 cycles due to worsening of renal function after the third cycle (glomerular filtration rate of 33 mL/min/1.73 m<sup>2</sup>). Nevertheless, he achieved complete response after 3 cycles of R-CHOP.

In June 2019, he experienced second locoregional recurrence and was prescribed a third line chemotherapy regimen of bendamustine 90 mg/m<sup>2</sup> and rituximab 375 mg/m<sup>2</sup>(FIGURE 2). The patient experienced no adverse event and achieved complete remission (CR) after 8 cycles of chemotherapy (FIGURE 3). The patient remained in CR at 7-month post treatment follow-up (FIGURE 4).

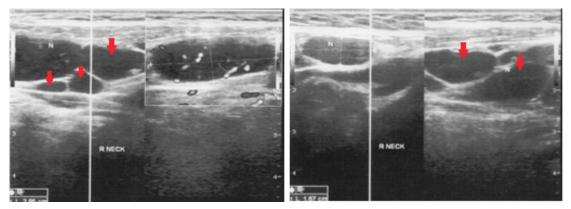

FIGURE 1. Cervical ultrasonography performed before initiation of rituximabbendamustinein May 2019. Multiple enlarged cervical lymph nodes were observed on right mid-jugular (left) and right-supraclavicular (right) cervical region.

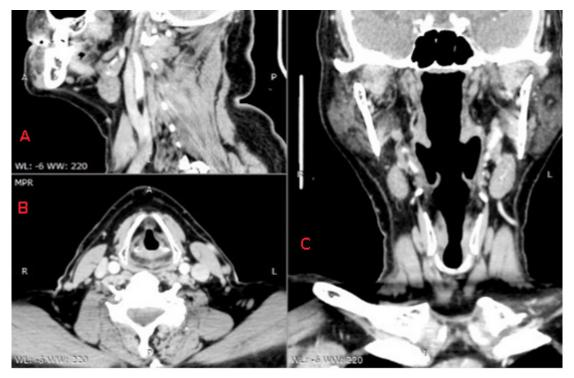

FIGURE 2. Sagittal (a), transverse (b), and coronal (c) view of cervical MSCT performed after 8 cycles of BR (May 2020) revealed no evidence of lymph node enlargement.

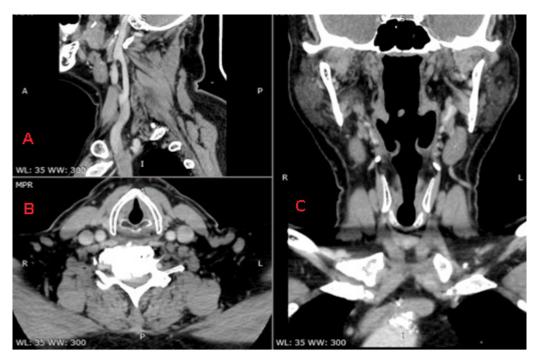

FIGURE 3. Sagittal (a), transverse (b), and coronal (c) view of cervical MSCT performed7 months after completion of BR (August 2020) revealed no evidence of lymph node enlargement.

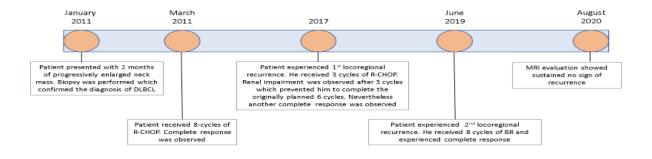

FIGURE 4. Timeline showing patient's course of disease.

#### **DISCUSSION**

We reported a case of relapsed DLBCL in frail elderly patient who achieved CR after 8 cycles of rituximab and bendamustine. He had sustained remission with no sign of disease recurrence at 7 months follow-up.

Treatment outcomes for DLBCL

patients have significantly improved the introduction of R-CHOP since regimen. However, up to 40% of patients with DLBCL do not achieve durable remission, requiring multiple lines of chemotherapy regimens.<sup>10,14</sup> standard therapies. Unfortunately. such as **R-CHOP** and rituximab, cyclophosphamide, vincristine, and

prednisone (R-CVP) are associated with multiple toxicities such as peripheral neuropathy, cardiac toxicities, myelosuppression, and alopecia. This presents a challenge in elderly patients which have decreased physiologic function and might not able to tolerate side-effects associated with R-CHOP. Our patient showed excellent response towards the first cycle of R-CHOP without any noticeable adverse event. He received another cycle of R-CHOP after the first locoregional recurrence and showed another CR. We chose to re-prescribe R-CHOP for this patient due to his extended period of remission (6 years) before recurrence, unfortunately he experienced renal function deterioration which prevented him from receiving full cycle.16

Bendamustine-based regimens, such as BR, can be considered as an option in the management of relapsed DLBCL. In randomized phase 3 clinical trials, bendamustine in combination with rituximab demonstrated efficacy and acceptable safety profiles compared with standard frontline regimens for indolent B cell NHL and mantle-cell lymphoma (the StiL study and the BRIGHT study).<sup>12-15</sup> Hammersen *et al.*<sup>20</sup> in retrospective analysis confirms R-B and R-mini-CHOP as reasonable treatment options for 1<sup>st</sup> line treatment of elderly and comorbid DLBCL-patients. Toxicity was well manageable in both treatment arms. Superior hematologic tolerability of R-B compared to R-mini-CHOP warrants a treatment recommendation in particular for patients with impaired hematologic reserve.<sup>21</sup> Hong *et al.*<sup>22</sup> confirmed the high efficacy and acceptable toxicity profile of BR in relapsed or refractory DLBCL patients in multicenter retrospective analysis of 58 patients. The median progression free survival was 3.9 months (95% confidence interval [CI]: 2.4–5.4 months), and the median overall survival was 6.7 months (95% CI: 4.7–8.7 months).<sup>22</sup> Increasing interest in BR as an upfront therapy has prompted a cost effectiveness analysis of this drug. When compared to RCHOP or RCVP regimens, the BR was found to be costeffective, and due to its more favorable toxicity profile it incurred lower costs related to adverse event management. Therefore, BR seems to possibly evolve to a therapeutic option in frail or slow-go DLBCL patients.<sup>9,12,18</sup>

## CONCLUSION

We observed excellent response and tolerability of bendamustine-rituximab regimen given to relapsed elderly DLBCL patient. Given the increasing evidence of its effectiveness, further understanding of bendamustine's safety and tolerability in special population, such as those with renal impairment, is crucial.

### ACKNOWLEDGMENT

The authors express gratitude toward the patient described in this report for the consent and support in publishing this manuscript.

## REFERENCES

- 1. Park SI, Grover NS, Olajide O, Asch AS, Wall JG, Richards KL, *et al.* A phase II trial of bendamustine in combination with rituximab in older patients with previously untreated diffuse large B-cell lymphoma. Br J Haematol 2016; 175(2): 281-9. https://doi.org/10.1111/bjh.14232
- Zeremski V, Jentsch-Ullrich K, Kahl C, Mohren M, Judith Eberhardt J, Fischer T, et al. Is bendamustinerituximab a reasonable treatment in selected older patients with diffuse large B cell lymphoma? Results from a multicentre, retrospective study. Ann Hematol 2019; 98: 2729-37. https://doi.org/10.1007/s00277-019-03819-3
- 3. McCloskey JK, Broome CM, Cheson

BD. Safe and effective treatment of aggressive non-hodgkin lymphoma with rituximab and bendamustine in patients with severe liver impairment. Clin Adv Hematol Oncol 2013; 11:184-9.

- 4. Pfreundschuh M. How I treat elderly patients with diffuse large B-cell lymphoma. Blood 2010;116: 5103-10. h t t p s : // d o i . o r g / 1 0 . 1 1 8 2 / blood-2010-07-259333
- 5. Boslooper K, Kibbelaar R, Storm H, Veeger NJGM, Hovenga S, Woolthuis G, et al. Treatment with rituximab, cyclophosphamide, doxorubicin, vincristine and prednisolone is beneficial but toxic in very elderly patients with diffuse large B-cell lymphoma: A population-based cohort study on treatment, toxicity and outcome. Leuk Lymphoma 2014; 55: 526-32.

https://doi.org/10.3109/10428194.201 3.810737

- 6. Chihara D, Westin JR, Oki Y, Ahmed MA, Bryan Do B, Fayad LE, *et al.* Management strategies and outcomes for very elderly patients with diffuse large B-cell lymphoma. Cancer 2016; 122(20):3145-3151. https://doi.org/10.1002/cncr.30173
- 7. Buske C, Hutchings M, Ladetto M, Goede V, Mey U, Soubeyran P, *et al.* ESMO Consensus Conference on malignant lymphoma: general perspectives and recommendations for the clinical management of the elderly patient with malignant lymphoma. Ann Oncol 2018; 29:544-62. https://doi.org/10.1093/annonc/mdx413
- 8. Elefante A, Czuczman MS. Bendamustine for the treatment of indolent non-Hodgkin's lymphoma and chronic lymphocytic leukemia. Am J Health Syst Pharm 2010; 67(9):713-23.

https://doi.org/10.2146/ajhp090328

9. Horn J, Kleber M, Hieke S, Schmitt-Gräff A, Wäsch R, Engelhardt M. Treatment option of bendamustine

combination with rituximab in frail in elderly and patients with aggressive B-non-Hodgkin lymphoma: rational, efficacy, and tolerance. Ann Hematol 2012: 91(10):1579-86.

https://doi.org/10.1007/s00277-012-1503-5

- 10. Aw A, Coyle K, Bence-Bruckler I, Bredeson CN, Coyle D. Bendamustine and rituximab versus conventional chemoimmunotherapy as a frontline treatment for patients with indolent B-cell lymphoma: a cost-effectiveness analysis. Blood 2016; 128(22):1186. https://doi.org/10.1182/blood. V128.22.1186.1186
- 11. Peyrade F, Jardin F, Thieblemont C, Thyss A, Emile JF. Castaigne S, *et al.* Attenuated immunochemotherapy regimen (R-miniCHOP) in elderly patients older than 80 years with diffuse large B-cell lymphoma: a multicentre, single-arm, phase 2 trial. Lancet Oncol 2011; 12:460-8. https://doi.org/10.1016/S1470-2045(11)70069-9
- 12. Rummel MJ, Al-Batran SE, Kim SZ, Welslau M, Hecker R, Kofahl-Krause D, *et al.* Bendamustine plus rituximab is effective and has a favorable toxicity profile in the treatment of mantle cell and lowgrade non-Hodgkin's lymphoma. J Clin Oncol 2005; 23:3383-9. h t t p s : // d o i . o r g / 1 0 . 1 2 0 0 / JCO.2005.08.100
- 13. Flinn IW, van der Jagt R, Kahl BS, Wood P, Hawkins TE, Macdonald D, et al. Randomized trial of bendamustine-rituximab or R-CHOP/ R-CVP in first-line treatment of indolent NHL or MCL: The BRIGHT study. Blood 2014; 123(19):2944-52. h t t p s : // d o i . o r g / 1 0 . 1 1 8 2 / blood-2013-11-531327
- 14. Rummel MJ, Gregory SA. Bendamustine's emerging role in the management of lymphoid malignancies. Semin Hematol 2011; 48(1): 24-36.

h t t p s : //d o i . o r g / 1 0 . 1 0 5 3 / j . seminhematol.2011.03.004

15. Weidmann E, Neumann A, Fauth F, Atmaca A, Al-Batran SE, Pauligk C, *et al.* Phase II study of bendamustine in combination with rituximab as first-line treatment in patients 80 years or older with aggressive B-cell lymphomas. Ann Oncol 2011; 22:1839-44.

https://doi.org/10.1093/annonc/mdq671

 Zelenetz AD, Gordon LI, Abramson JS, Advani RH, Bartlett NL, Caimi PF, *et al.* B-cell lymphomas, version 3.2019: featured updates to the NCCN Guidelines. J Natl Compr Cancer Netw 2019; 17(6): 650-61. https://doi.org/10.6004/inccn.2019.0029

17. Storti S, Spina M, Pesce EA, Salvi F, Merli M, Ruffini A, *et al.* Rituximab plus bendamustine as front-line treatment in frail elderly (>70 years) patients with diffuse large b-cell non-hodgkin lymphoma: a phase II multicenter study of the fondazione italiana linfomi. Haematologica 2018; 103(8):1345-50.

h t t p s : // d o i . o r g / 1 0 . 3 3 2 4 / haematol.2017.186569

18. Hammersen J, Sommer M, Gössel C, Teichgräber U, Hahnfeld S, Scholl S, *et al.* Safety and efficacy of bendamustine in patients with aggressive non-Hodgkin lymphomas (NHL). Blood 2013; 122(21):4371. https://doi.org/10.1182/blood. V122.21.4371.4371

- 19. Cheng CL, Liu JH, Chou SC, Yao M, Tang JL, Tien HF. Retrospective analysis of frontline treatment efficacy in elderly patients with diffuse large B-cell lymphoma. Eur J Haematol 2018; 101(1):28-37. https://doi.org/10.1111/ejh.13069
- 20. Hammersen J, Rüthrich MM, Kleber M, Wedding U, Sommer M, Müller D, et al. R-Mini-CHOP versus R-rendamustine as primary treatment for diffuse large B-cell lymphoma (DLBCL) in elderly and comorbid patients. Blood 2014; 124(21):5436. https://doi.org/10.1182/blood. V124.21.5436.5436
- 21. Juul MB, Jensen PH, Engberg H, Wehberg S, Dessau-Arp A, Haziri D, *et al.* Treatment strategies and outcomes in diffuse large B-cell lymphoma among 1011 patients aged 75 years or older: a Danish population-based cohort study. Eur J Cancer 2018; 99:86-96. https://doi.org/10.1016/j.ejca.2018.05.006
- 22. Hong JY, Yoon DH, Suh C, Kim WS, Kim SJ, Jo JC, *et al.* Bendamustine plus rituximab for relapsed or refractory diffuse large B cell lymphoma: a multicenter retrospective analysis. Ann Hematol 2018; 97(8):1437-43. https://doi.org/10.1007/s00277-018-3317-6